MD AYAZKHAN

25/08/2020 17:35:53

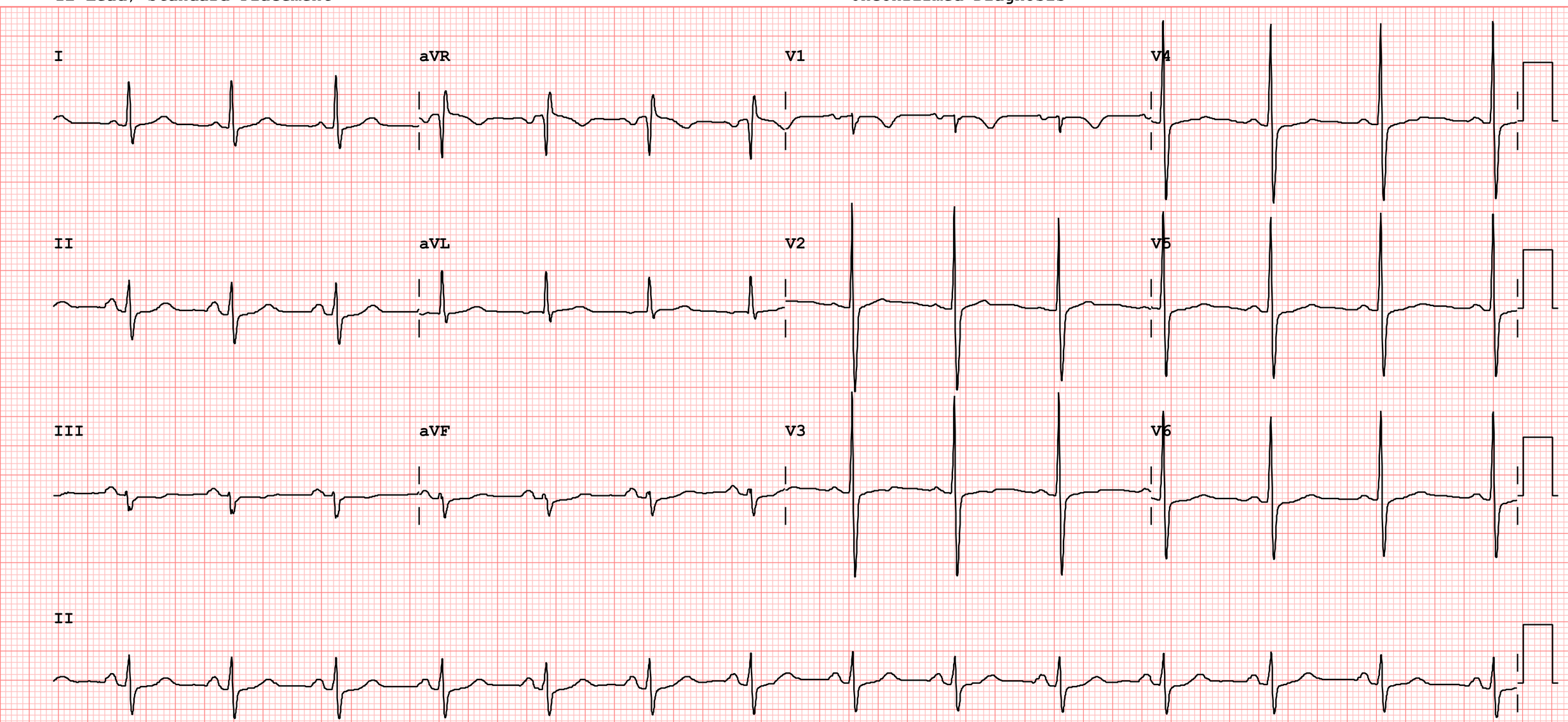
38 Years | Male | SRINIVASA HEART CENTRE,HNK,WGL.

Rate	84	. SINUS RHYTHM	normal P axis, V-rate 50- 99
RR	714	. LEFT AXIS DEVIATION	QRS axis (-30,-90)
PR	147	. BORDERLINE T WAVE ABNORMALITIES	T/QRS ratio < 1/20 or flat T
QRSD	80		
QT	353		
QTcB	418		
QTcF	395		
--AXIS--			
P	65		
QRS	-33		
T	23		

- BORDERLINE ECG -

12 Lead; Standard Placement

Unconfirmed Diagnosis



Device: | Speed: 25 mm/sec | Limb: 10 mm/mV | Chest: 10.0 mm/mV | F 60~ 0.15-150 Hz | 100B CL | P?